Triage MRI followed by MRI-targeted biopsy for men with suspected prostate cancer: a decision analysis





¹London School of Hygiene and Tropical Medicine ²University College London, UK

Introduction

Evidence of the benefit of treating prostate cancer with radical treatment, such as surgery, is limited¹. Improving the selection of patients for radical treatment may be the key to improving patient outcomes.

One such approach could be to image all men with MRI and carry out an MRI-targeted biopsy in those with an MRI lesion. Consequently, patients without suspicion of significant cancer on MRI would avoid a prostate biopsy.

Despite annually diagnosing over 40,000 men with prostate cancer in the UK, little is known about the clinical effectiveness of the current diagnostic approach and how this might compare to the alternative of using imaging upfront.

Aim: To compare MRI for all, followed by MRI-Targeted biopsy if positive, to TRUS biopsy for all to diagnose prostate cancer

Methods

We used a decision tree to draw together the best available evidence in order to compare a simplified version of the standard diagnostic pathway (TRUS for all) with a new pathway (MRI for all, then MRI-targeted biopsy if positive). We consider the prevalence of clinically significant prostate cancer (conservatively defined as a cancer volume of ≥0.2cc) to be 50% based on a multi-centre retrospective analysis of template prostate mapping biopsy data.

Figure 1 – Structure of the decision tree







Diagnostic data for prostate cancer biopsies is limited; the gold standard, pathological data, is only available for men who went on to have surgery. Template mapping (TPM) biopsy is often used as a reference test in the absence of pathological data.

We assume MRI-targeted biopsy to be as good as but not better than TRUS at correctly identifying men with clinically insignificant disease or no cancer. All test accuracy data used is listed below.

Table 1 – Test accuracy input data

Study	Patient population	Index Test	Reference test	Sensitivity	Specificity
Lecornet 2012 ²	96 men who had undergone surgery for bladder cancer and were found to have prostate cancer	Simulated TRUS	pathology	0.5	0.9
Arumainayagam 2012 ³	64 UK men; 51 of whom had a previous cancer diagnosis on TRUS.	MRI	5mm-TPM	0.9	0.4
Kasivisvanathan 2012 ⁴	182 men; 78 biopsy naive, 32 prior –ve and 72 had a prior +ve	MRI-TB	20 sector- TPM	0.75	0.9 (assumed)

Results

Given a prevalence of clinically significant prostate cancer of 50%, the use of a triage MRI followed by MRI-targeted biopsy in a hypothetical cohort of 1000 men could avoid biopsies in 250 men compared to the current pathway.

Given the assumptions in our base case, MRI followed by MRItargeted biopsy will identify 338 men with significant prostate cancer correctly [= prevalence*sens_MRI*sens_MRITB] and 30 men erroneously as having prostate cancer

[= (1-prevalence)*(1-spec_MRI)*(1-spec_MRITB)].

Corresponding figures for TRUS biopsy are 250 men identified correctly and 50 men identified erroneously as having cancer.

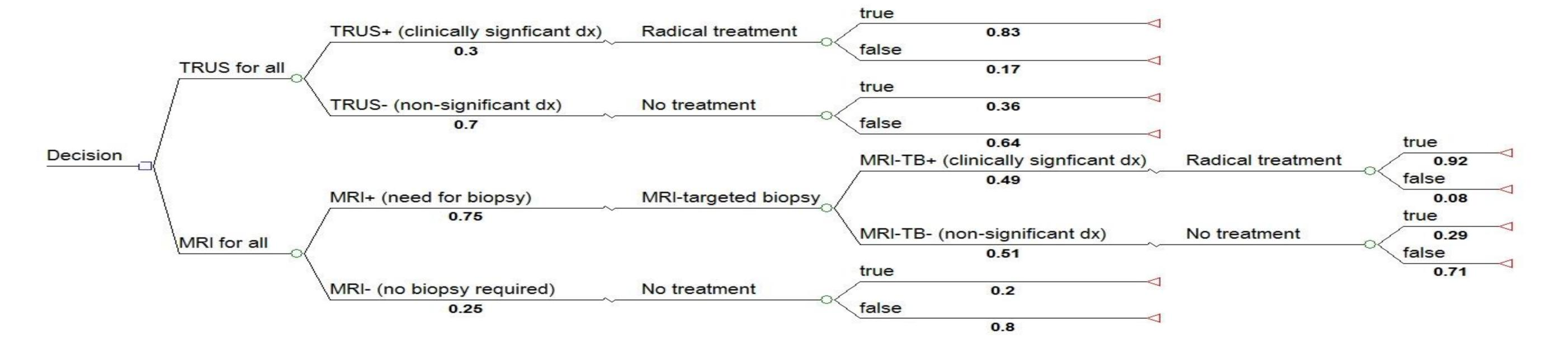

Conclusion:

By using MRI as a triage test, a quarter of all men who enter the current pathway could avoid a prostate biopsy.

MRI followed by MRI-TB dominates the current strategy of TRUS in all men; in a hypothetical cohort of 1000 men with suspected prostate cancer it will correctly identify 88 more men with significant cancer and 20 more men with no cancer.

Further studies are needed to quantify the relative costs and quality-adjusted life expectancy before it can be concluded that the new strategy is worth adopting.

References

1. Wilt TJ, Brawer MK, Jones KM, Barry MJ, Aronson WJ, Fox S, et al. Radical prostatectomy versus observation for localized prostate cancer. N Engl J Med. 2012 Jul 19;367(3):203-13.

2. Lecornet E, Ahmed HU, Hu Y, Moore CM, Nevoux P, Barratt D, et al. The accuracy of different biopsy strategies for the detection of clinically important prostate cancer: a computer simulation. J Urol. 2012 Sep;188(3):974-80.

3. Arumainayagam N, Ahmed HU, Moore CM, Freeman A, Allen C, Sohaib SA, et al. Multiparametric MR Imaging for Detection of Clinically Significant Prostate Cancer: A Validation Cohort Study with Transperineal Template Prostate Mapping as the Reference Standard. Radiology. 2013 April 5, 2013.

4. Kasivisvanathan V, Dufour R, Moore CM, Ahmed HU, Abd-Alazeez M, Charman SC, et al. Transperineal Template Prostate Biopsy in the Detection of Clinically Significant Prostate Cancer. J Urol. 2012 Oct 11.

Note:

This publication presents independent research commissioned by the Health Innovation Challenge Fund (HICF-T4-310), a parallel funding partnership between the Wellcome Trust and the Department of Health. The views expressed in this publication are those of the author(s) and not necessarily those of the Wellcome Trust or the Department of Health.